



PATIENT PRESENTING CLINICAL SIGNS

Belle Pratt History: Jejunal enterotomy 2 days ago for foreign body. Vomiting/regurgitating since then with aspiration pneumonia. On Cerenia and ondansetron.

SPECIES Physical Examination: N/A.

Canine Urinalysis: N/A.

BREED CBC: N/A.

Doodle Serum Biochemistry: N/A.

Radiographic Findings: N/A.

SEX

FS

Age

5 months

ULTRASONOGRAPHIC EXAMINATION OF THE ABDOMEN

Urinary System

Full urinary bladder with a normal thickness and appearance of the wall. Normal anechoic urine with no sediment or uroliths evident.

WEIGHT

26 #

Normal trigone area, proximal urethra (0.3 cm), and iliac blood vessels.

Iliac lymphadenomegaly (0.8 x 2 cm) with normal shape and echogenic appearance. Ureters not visualized.

INTERPRETED BY

Remo Lobetti, BVSc,
MMedVet (Med), PhD, Dipl.
ECVIM

Normal renal size (both 5.9 cm) with normal echogenic appearance, cortico-medullary differentiation, pelvis, and capsule.

Reproductive System

N/A.

IMAGING PERFORMED BY

Sonya Myers, DVM

Adrenal Glands

Normal position, echogenic appearance, shape, and size. Left 0.42/0.43 cm, right 0.46/0.57 cm.

HOSPITAL NAME

Oviedo Veterinary Care and
Emergency

Spleen

Normal size and echogenic appearance. Smooth homogenous parenchyma, regular curvilinear capsule, and normal vasculature. No evidence of inflammatory, neoplastic, infarction, or infiltrative changes noted.

REFERRING VET

Dr Cosgriff

Liver

INVOICE

303727

Normal size, echogenic appearance, portal markings, and regular curvilinear capsule. No nodules or masses evident. Full gall bladder containing normal anechoic bile. Normal thickness and echogenic appearance of the gall bladder wall. Normal bile duct (0.3 cm).

DATE

1/3/23



PATIENT *Gastrointestinal*

Belle Pratt Segmental thickening of the stomach (0.51 cm), duodenum (0.58 cm) and small intestine (0.53 cm) with no loss of layering or distension of the lumen. Normal appearance of the ileo-cecal junction and colon with no loss of layering, normal wall thickness (colon 0.17 cm) and peristaltic activity, and no distension of the lumen. Gas and fluid within the stomach, segmental fluid accumulation within the proximal small intestine, and ileus. Corrugated appearance of the small intestine. Normal appearance of the surgical site with hyperechogenic appearance of the surrounding mesentery.

BREED

Doodle *Pancreas*

SEX

Normal size (right 1.3 cm) and echogenic appearance Regular capsule. Normal echogenic appearance of the mesentery and fat surrounding the pancreas.

FS

Free Abdomen

Age

5 months

Mesenteric lymphadenomegaly (0.7 x 3.8 cm) with normal shape and echogenic appearance. No ascites.

WEIGHT

26 #

ULTRASONOGRAPHIC FINDINGS

Primary Findings:

- Lymphadenomegaly.
- Intestinal ileus.

INTERPRETED BY

Secondary Findings:

- None.

Remo Lobetti, BVSc,
MMedVet (Med), PhD, Dipl.
ECVIM

IMAGING PERFORMED BY

Sonya Myers, DVM

HOSPITAL NAME

INTERPRETATION OF THE FINDINGS & FURTHER RECOMMENDATIONS

On this ultrasound there is no evidence of dehiscence. The appearance of the mesentery and lymphadenomegaly is consistent with the recent surgery.

Oviedo Veterinary Care and
Emergency

Further assessment would be serum electrolytes that could be considered would be analysis of ascitic fluid and Coombs' test.

REFERRING VET

Dr Cosgriff

Initial therapy would be correction of electrolyte anomalies as needed, feeding an intestinal diet, continuing with the Cerenia and ondansetron, and adding prokinetics (metoclopramide, cisapride).

INVOICE

303727

DATE

1/3/23



PATIENT IMAGES

Belle Pratt **Small intestine**

SPECIES

Canine

BREED

Doodle

SEX

FS

Age

5 months

WEIGHT

26 #



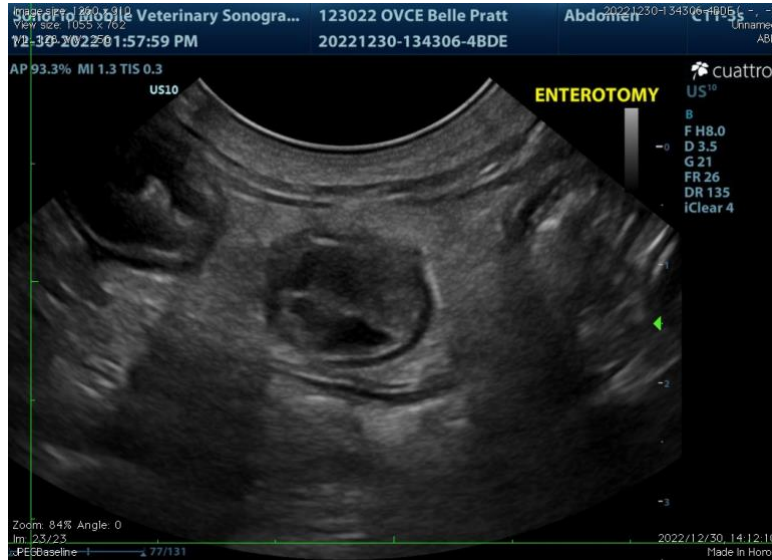

Lymph node/mesentery

INTERPRETED BY

Remo Lobetti, BVSc, MMedVet (Med), PhD, Dipl. ECVIM

IMAGING PERFORMED BY

Sonya Myers, DVM

HOSPITAL NAME

Oviedo Veterinary Care and Emergency

REFERRING VET

Dr Cosgriff



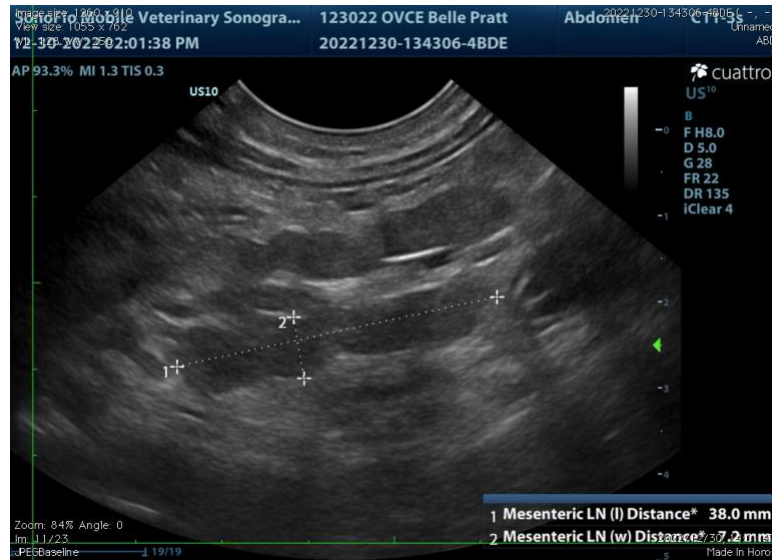

INVOICE

303727

DATE

1/3/23

The information and recommendations provided are based on the images presented by the referring veterinarian. No evaluation can be communicated regarding pathology that was not visible in the image/video clips provided.

Thank you for this referral. If the clinical or image interpretation does not parallel your findings or if I can be of any further assistance, please contact me.

Remo Lobetti, BVSc, MMedVet (Med), PhD, Dipl. ECVIM (Internal Medicine)
rlobetti@mweb.co.za